

Detection and Characterization of Focal Liver Lesions using Respiratory-Triggered Diffusion-Weighted MR Imaging (DWI)

Konstantin Holzapfel; Melanie Bruegel; Matthias Eiber; Ernst J. Rummeny; Jochen Gaa

Department of Radiology, Technical University Munich, Germany

Diffusion-weighted MR imaging (DWI), theoretically described as far back as the 1950s and 1960s by Carr/Purcell and Stejskal/Tanner [1, 2], has become an established method in neuroradiology since the introduction of the intravoxel incoherent motion technique by Le Bihan and coworkers in 1988 [3]. Due to a number of technical challenges, the use of DWI was initially confined to the brain with its low incidence of movement artifacts and the high homogeneity and signal-to-noise ratio (SNR) of brain tissue. Physiological motion artifacts (e.g. motility of the bowel, cardiac pulsation, respiratory motions) and the heterogeneous composition of many extracranial organs had precluded the application of DWI in body imaging until a series of technologic advances such as the development of echo-planar imaging (EPI), high-gradient amplitudes, multichannel coils and parallel imaging techniques enabled the acquisition of high quality diffusion-weighted images of the body. Over the last few years, DWI has become increasingly used in extracranial organs to detect and characterize tumors for the functional evaluation of different organs and for response evaluation in oncology (for review see [4, 5]).

The term 'diffusion' defines the random thermally induced motion of water molecules in biologic tissues ('Brownian motion'). The addition of motion probing gradient (MPG) pulses to MR sequences allows quantifying the combined effects of capillary perfusion

('pseudodiffusion') and diffusion in vivo by means of the apparent diffusion coefficient (ADC). For DWI, diffusion gradients are applied before and after the 180°-pulse of a single-shot spin-echo echoplanar imaging (SSEPI) sequence, for example. The b-value represents the diffusion factor [s/mm^2] and represents amplitude and duration of the diffusion gradients. The ADC [mm^2/s] describes the slope of the curve of signal intensity vs. b-value, and is calculated using the following formula: $ADC = (\ln S_1/S_2)/(b_2 - b_1)$ where b_1 and b_2 are motion-probing gradient factors (diffusion factors) of sequences S_1 and S_2 , and S_1 and S_2 are signal intensities in these sequences.

Liver DWI protocol used in our institution [6]

At the Department of Radiology of the Technical University of Munich we use a SSEPI sequence at a 1.5T scanner (MAGNETOM Avanto) for DWI. MR imaging is performed with two six-channel body phased array coils anterior and two spine clusters (three channels each) posterior. As image quality of respiratory-triggered sequences has been shown to be superior to breath-hold sequences, we obtain diffusion-weighted images applying respiratory-triggering using prospective acquisition correction (PACE). A single-shot EPI readout is preceded by a diffusion-sensitizing block consisting of two 180° radiofrequency pulses and four motion probing gradient (MPG) pulses in order to reduce the influence of eddy currents compared to

the conventional Stejskal-Tanner preparation. The technical parameters are as follows: echo time: 69 ms; echo train length: 58; echo spacing: 0.69; receiver bandwidth: 1,736 Hz/pixel; spectral fat saturation; field of view: 263 × 350 mm; matrix: 144 × 192; number of signal averages: 3; section thickness: 5 mm; intersection gap: 0.5 mm; 30–45 transverse sections acquired; ≈ 4–6 min acquisition time, b-values of 50, 300 and 600 s/mm^2 . Integrated parallel imaging techniques (iPAT) by means of generalized autocalibrating partially parallel acquisitions (GRAPPA) with a twofold acceleration factor is used to shorten the echo train length.

Detection of focal liver lesions using DWI

Over the last few years several studies have investigated the use of DWI in the detection of focal liver lesions (FLL). DWI was superior to T2-weighted sequences [7–10] and to superparamagnetic iron oxide (SPIO)-enhanced MR imaging in the detection of focal liver lesions [11]. The detection of small FLLs in particular seems to be significantly improved by DWI [7, 9, 10] (Fig. 1). High SNRs and high lesion-to-liver signal intensity ratios are seen especially at low b values alleviating the depiction of focal liver lesions. In addition, the 'black blood effect' of diffusion-weighted images makes it easier to distinguish small FLLs from hepatic vessels. Furthermore, DWI seems to improve the perceptibility of FLLs, especially of hepatocellular car-



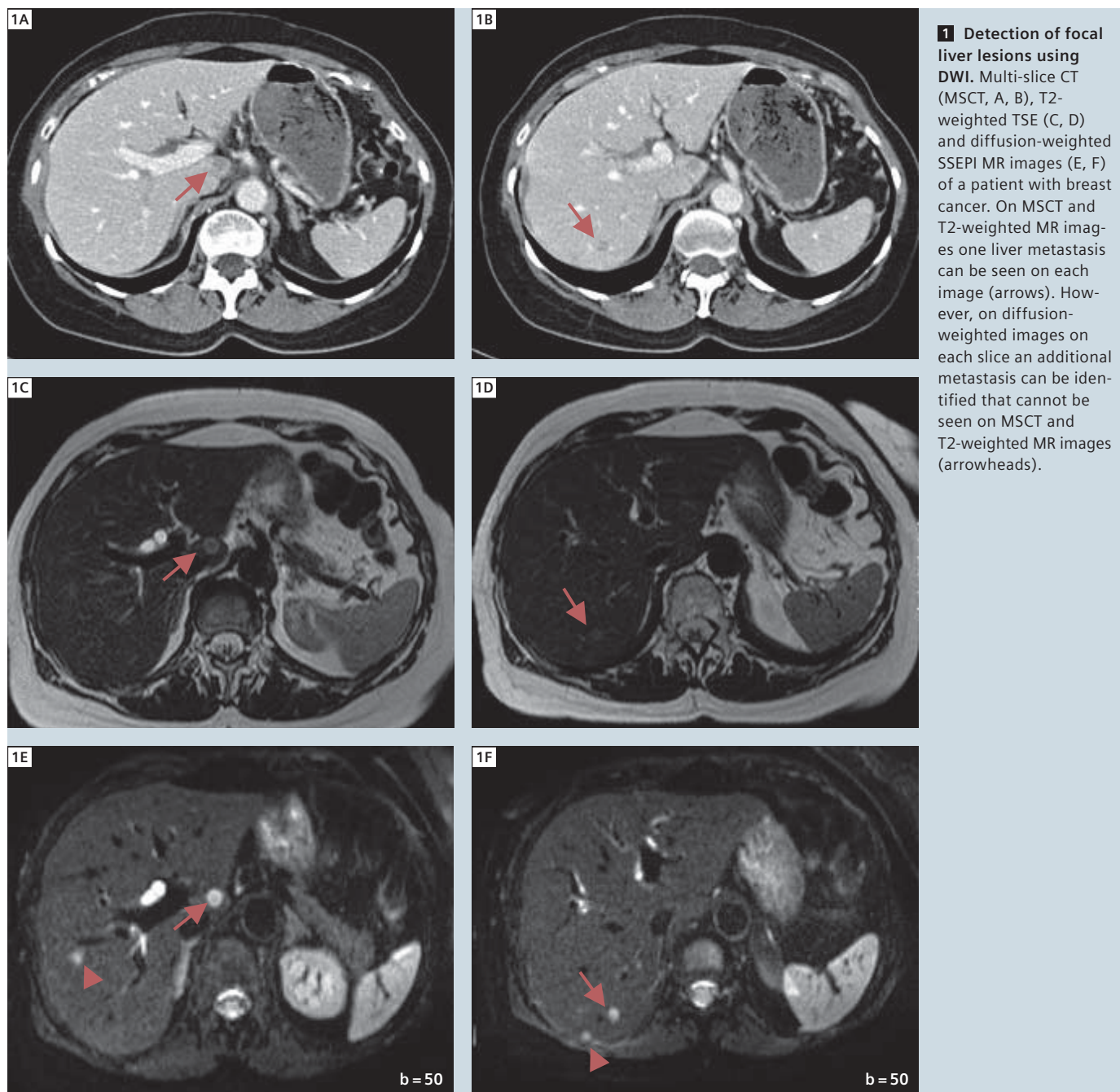

cinomas (HCCs) in patients with liver cirrhosis as that the heterogeneity and increased signal intensity of the cirrhotic liver parenchyma as a result of nodular regeneration, fibrosis, and scarring appears to be less pronounced on DWI compared to T2-weighted images [7]. However, in one study DWI was inferior to Manganese dipyridoxyl-diphosphate (MnDPDP)-enhanced MRI in the detection of FLLs [12] and the potential benefit of DWI in association or compared

with conventional gadolinium-enhanced liver MR imaging remains to be investigated [7].

Characterization of focal liver lesions using DWI

Differences in cellularity between benign and malignant liver lesions resulting in different diffusion properties of water protons within these lesions are reflected by different ADC values measured by DWI. Typically, benign liver le-

sions like cysts or hemangiomas that are hypocellular compared to liver parenchyma allow relatively unhindered diffusion of water protons resulting in high ADC values (e.g. $\sim 2 \times 10^{-3} \text{ mm}^2/\text{s}$ in hemangiomas, $\sim 3 \times 10^{-3} \text{ mm}^2/\text{s}$ in cysts) compared to low ADC values in commonly hypercellular malignant liver lesions such as metastases or HCCs (e.g. $1.1 - 1.3 \times 10^{-3} \text{ mm}^2/\text{s}$ in HCCs and $1.1 - 1.4 \times 10^{-3} \text{ mm}^2/\text{s}$ in metastases) where diffusion of water protons is



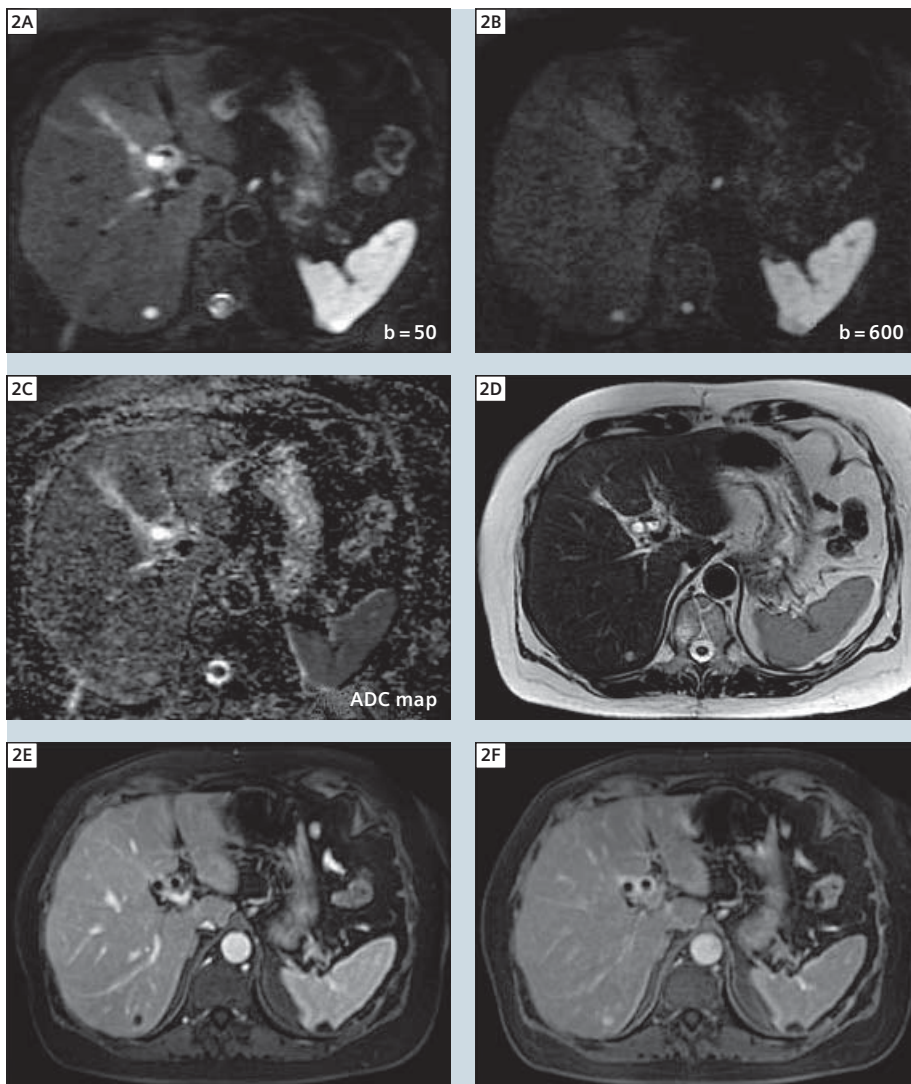

2 Characterization of focal liver lesions by DWI. Diffusion-weighted SSEPI (A–C), T2-weighted TSE (D) and Gd-enhanced T1-weighted MR images (3D Volume Interpolated Breathhold Examination [VIBE] with fat saturation, E, F) in a patient with pancreatic cancer. A small focal liver lesion in segment 7 is hyperintense on the b-50 image (A), shows signal loss at a high b-value (B) and thus, a moderately high ADC value ($1.96 \times 10^{-3} \text{ mm}^2/\text{s}$, c) typically seen in hemangiomas. The lesion is hyperintense on the T2-weighted image (D) and shows centripetal enhancement on dynamic post-contrast images (E, F), features typical for hemangiomas.

more restricted [6] (Figs. 2, 3). Thus, several studies have identified significantly lower ADC values in malignant compared to benign FLLs [6, 7, 13]. A feasible threshold ADC for differentiating benign from malignant FLLs would be $1.5 - 1.7 \times 10^{-3} \text{ mm}^2/\text{s}$ [6]. As in the brain, secondary to highly viscous pus containing proteinaceous fluid and necrotic cells, hepatic abscesses show extremely low ADC values in most cases and therefore are an exception to this rule [14, 15]. However, the differentiation between benign solid FLLs like focal nodular hyperplasia (FNHs) and adenomas from malignant lesions often is impossible by DWI as there is considerable overlap of ADC values between both groups. Furthermore, although mean ADC values of hemangiomas and

metastases are significantly different, characterizing a single liver lesion by means of the ADC value prospectively can be difficult. Thus, in our opinion, DWI should be used as a complementary method in the characterization of FLLs.

DWI for response evaluation of treated liver tumors

The value of DWI in the detection and prediction of tumor response to chemotherapy, radiation therapy, or other modalities is increasingly studied. Effective anticancer treatment results in lysis of tumor cells, loss of cell membrane integrity, increased extracellular space, and, consequently, an increase in water diffusion reflected by a rising ADC value [5]. Promising animal studies report a significant rise in ADC values in patients

with HCC who respond to transcatheter arterial chemoembolization [16]. In addition, amongst patients with colorectal hepatic metastases, an increase in ADC was observed in those with at least a partial response to treatment, while no ADC increase was observed in non-responders [17]. Furthermore, in the same study, metastases with low baseline ADC values have been shown to respond better to chemotherapy than tumors that exhibit high pre-treatment ADC values [17]. One possible explanation is that tumors with high pre-treatment ADC values are likely to be more necrotic than those with low values. Necrotic tumors frequently are hypoxic, acidotic, and poorly perfused, leading to diminished sensitivity to chemotherapy and to radiation therapy [5].



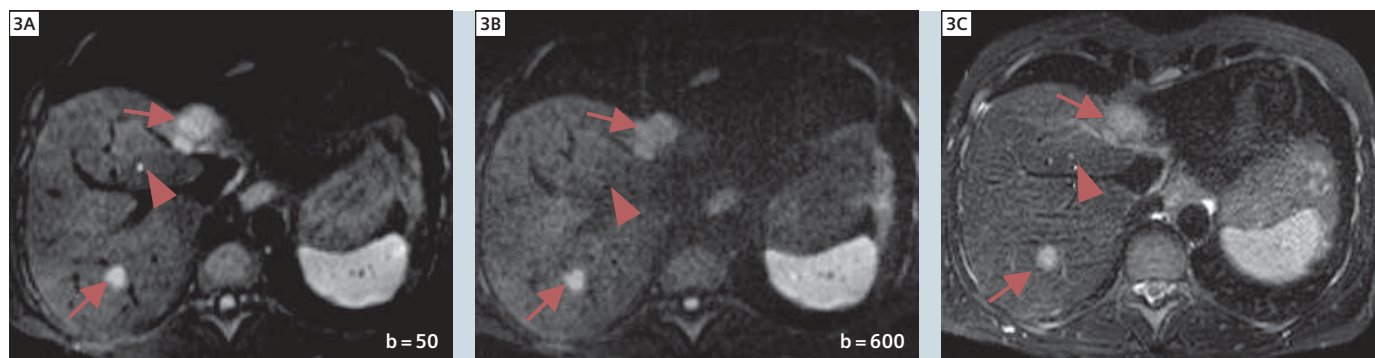

3 Characterization of focal liver lesions by DWI. Diffusion-weighted SSEPI (A, B) and fat-saturated T2-weighted TSE MR images (C) in a patient with rectal cancer. Two metastases (arrows) are hyperintense both on the b-50 (A) and b-600 image (B) resulting in low ADC values (1.18 and $1.27 \times 10^{-3} \text{ mm}^2/\text{s}$, respectively) typically seen in malignant liver lesions. A small cyst (arrowhead) is hyperintense on the b-50 image (A) but shows considerable signal loss on the b-600 image (B) resulting in a high ADC value ($2.79 \times 10^{-3} \text{ mm}^2/\text{s}$). Note that on the T2-weighted image the small cyst can hardly be differentiated from a small metastasis (C).

Conclusion

In summary, DWI is a valuable tool in the detection of FLLs, especially with regard to small lesions. In the characterization of FLLs, DWI is of use as an additional, complementary method being interpreted in conjunction with other MR sequences. Finally, DWI seems to have great potential in the response evaluation of treated liver tumors: This has to be investigated in further studies.

Contact

Konstantin Holzapfel, M.D.
 Technical University Munich
 Dept. of Radiology
 holzapfel@roe.med.tum.de

References

- Carr HY, Purcell EM (1954) Effects of diffusion on free precession in nuclear magnetic resonance experiments. *Phys Rev* 94:630–638.
- Stejskal EO, Tanner JE (1965) Spin diffusion measurements: spin echoes in the presence of a time-dependent field gradient. *J Chem Phys* 42:288–292.
- Le Bihan D, Breton E, Lallemand D, Aubin ML, Vignaud J, Laval-Jeantet M (1988) Separation of diffusion and perfusion in intravoxel incoherent motion MR imaging. *Radiology* 168:497–505.
- Thoeny HC, De Keyser F (2007) Extracranial applications of diffusion-weighted magnetic resonance imaging. *Eur Radiol* 17:1385–1393.
- Koh DM, Collins DJ (2007) Diffusion-weighted MRI in the body: applications and challenges in oncology. *AJR Am J Roentgenol* 188:1622–1635.
- Bruegel M, Holzapfel K, Gaa J, Woertler K, Waldt S, Kiefer B, Stemmer A, Ganter C, Rummeny EJ (2008) Characterization of focal liver lesions by ADC measurements using a respiratory triggered diffusion-weighted single-shot echo-planar MR imaging technique. *Eur Radiol* 18:477–485.
- Parikh T, Drew SJ, Lee VS, Wong S, Hecht EM, Babb JS, Taouli B (2008) Focal liver lesion detection and characterization with diffusion-weighted MR imaging: comparison with standard breath-hold T2-weighted imaging. *Radiology* 246:812–822.
- Zech CJ, Herrmann KA, Dietrich O, Horger W, Reiser MF, Schoenberg SO (2008) Black-blood diffusion-weighted EPI acquisition of the liver with parallel imaging: comparison with a standard T2-weighted sequence for detection of focal liver lesions. *Invest Radiol* 43:261–266.
- Coenegrachts K, Delanote J, Ter Beek L, Haspe-slagh M, Bipat S, Stoker J, Van Kerkhove F, Steyaert L, Rigauts H, Casselman JW (2007) Improved focal liver lesion detection: comparison of single-shot diffusion-weighted echoplanar and single-shot T2 weighted turbo spin echo techniques. *Br J Radiol* 80:524–531.
- Bruegel M, Gaa J, Waldt S, Woertler K, Holzapfel K, Kiefer B, Rummeny EJ (2008) Diagnosis of hepatic metastases: comparison of respiration-triggered diffusion-weighted echo-planar MRI and five T2-weighted turbo spin-echo sequences. *AJR Am J Roentgenol* (in press).
- Nasu K, Kuroki Y, Nawano S, Kuroki S, Tsukamoto T, Yamamoto S, Motoori K, Ueda T (2006) Hepatic metastases: diffusion-weighted sensitivity-encoding versus SPIO-enhanced MR imaging. *Radiology* 239:122–130.
- Koh DM, Brown G, Riddell AM, Scurr E, Collins DJ, Allen SD, Chau I, Cunningham D, deSouza NM, Leach MO, Husband JE (2008) Detection of colorectal hepatic metastases using MnDPDP MR imaging and diffusion-weighted imaging (DWI) alone and in combination. *Eur Radiol* 18:903–910.
- Taouli B, Vilgrain V, Dumont E, Daire JL, Fan B, Menu Y (2003) Evaluation of liver diffusion isotropy and characterization of focal hepatic lesions with two single-shot echo-planar MR imaging sequences: prospective study in 66 patients. *Radiology* 226:71–78.
- Chan JH, Tsui EY, Luk SH, Fung AS, Yuen MK, Szeto ML, Cheung YK, Wong KP (2001) Diffusion-weighted MR imaging of the liver: distinguishing hepatic abscess from cystic or necrotic tumor. *Abdom Imaging* 26:161–165.
- Holzapfel K, Rummeny E, Gaa J (2007) Diffusion-weighted MR imaging of hepatic abscesses: possibility of different apparent diffusion coefficient (ADC)-values in early and mature abscess formation. *Abdom Imaging* 32:538–539.
- Chen CY, Li CW, Kuo YT, Jaw TS, Wu DK, Jao JC, Hsu JS, Liu GC (2006) Early response of hepatocellular carcinoma to transcatheter arterial chemoembolization: choline levels and MR diffusion constants—initial experience. *Radiology* 239:448–456.
- Koh DM, Scurr E, Collins D, Kanber B, Norman A, Leach MO, Husband JE (2007) Predicting response of colorectal hepatic metastasis: value of pretreatment apparent diffusion coefficients. *AJR Am J Roentgenol* 188:1001–1008.